

Case Report

Complication related to colostomy orifice: intestinal evisceration

VALDEMIR JOSÉ ALEGRE SALLES¹, EDUARDO SABA², ENDRIGO RODRIGUES PISSININ³,
EDUARDO RUBENS FRANCISCO ARGUELLO³, HUGO NUNES MACHADO FILHO³

¹Assistant Professor; Doctor at the Universidade de Taubaté (UNITAU); Associate Member of Sociedade Brasileira de Coloproctologia – São Paulo (SP); General Surgeon at the Hospital Regional do Vale do Paraíba – Taubaté (SP), Brazil. ²General Surgeon fo the Hospital Regional do Vale do Paraíba – Taubaté (SP); Assistant Professor at UNITAU – Taubaté (SP), Brazil. ³General Surgeons at the Hospital Regional do Vale do Paraíba – Taubaté (SP), Brazil.

SALLES VJA, SABA E, PISSININ ER, ARGUELLO ERF, MACHADO FILHO HN. Complication related to colostomy orifice: intestinal evisceration. *J Coloproctol*, 2011;31(4):397-400.

ABSTRACT: Intestinal evisceration at the site of a stoma is a rare event, with high morbimortality. Its clinical manifestation often occurs between the sixth and seventh days after surgery. The risk factors most frequently related to evisceration are: increased intra-abdominal pressure, digestive tract cancer surgery, emergency surgery and stomas in the surgical incision. The authors report the case of a male patient, aged 62, suffering from adenocarcinoma of the rectum with obstructive acute abdomen, who underwent loop transversotomy for decompression. On the fourth day after surgery, he had a bronchospasm crisis, with evisceration of ileum and colon through the colostomic hole. The association of some triggering factors, such as emergency surgery, colorectal malignant neoplasm, increased intra-abdominal pressure and technical failure of colostomy were decisive in the development of this rare peri-colostomy complication.

Keywords: dehiscence; evisceration; colostomy; wound closure techniques; complications.

INTRODUCTION

Complications at the colostomy site show variable incidence, with the most frequent of them occurring in the immediate postoperative period, such as: necrosis, colocutaneous fixation dehiscence, retraction, hemorrhage, cellulitis and abscess¹⁻⁴, with no difference if appearing 30 days after the surgery, when complications usually occur in approximately 39% of the cases⁵.

Local factors that influence the incidence of complications include: stoma topography, involvement of rectus abdominis muscle, preoperative demarcation, stoma diameter, transposition on intra- or extraperitoneal plane with fascia fixation, aponeurotic closure, emergency surgery and stoma type⁶, as well as higher predominance associated with females and obesity⁷.

Due to the low frequency of this type of complication, but associated with high morbidity, the authors decided to report this case, discussing the factors predisposing to intestinal evisceration and the adopted therapeutic option.

CASE REPORT

A 62-year-old male patient was admitted to the emergency sector of the Hospital Regional do Vale do Paraíba with obstructive acute abdomen and was submitted to loop transversotomy for decompression. He had middle rectum adenocarcinoma and was taking an oncologic neoadjuvant treatment. His comorbidity was chronic obstructive pulmonary disease associated with systemic arterial hypertension, both under proper clinical control. On the fourth post-operative day, with functional colostomy and without relevant clinical alterations, the patient had a bronchospasm crisis with intermittent cough and intense pain at the colostomy site. Despite the clinical measures adopted, his respiratory condition was worsened, requiring a mechanical ventilation support, and he was transferred to the Intensive Care Unit (ICU). During this respiratory decompensation, he presented evisceration of ileum and colon

Study carried out at the Hospital Regional do Vale do Paraíba – Taubaté (SP), Brazil.

Financing source: none.

Conflict of interest: nothing to declare.

Submitted on: 03/05/11

Approved on: 28/11/11

through the colostomic hole (Figure 1), although he remained with the colocutaneous fixation tube in the intestinal segment (Figure 2). He was then submitted to an urgency surgery, with surgical approach through the colostomy site, and the peritoneum-aponeurotic hole diameter was corrected, reducing it by using simple suturing, with separate stitches of unabsorbable wire (zero nylon®). In surgical exploration, microperforations were observed in a restricted area of eviscerated colon, which determined the partial resection of transverse colon followed by terminal colostomy and mucosa fistula. The patient presented satisfactory clinical progress and was discharged from the hospital, with scheduled elective rectosigmoidectomy.



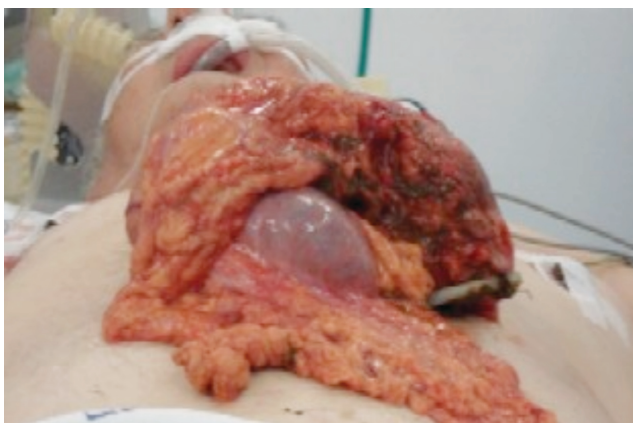

Figure 1. Voluminous intestinal evisceration through the colostomic site.



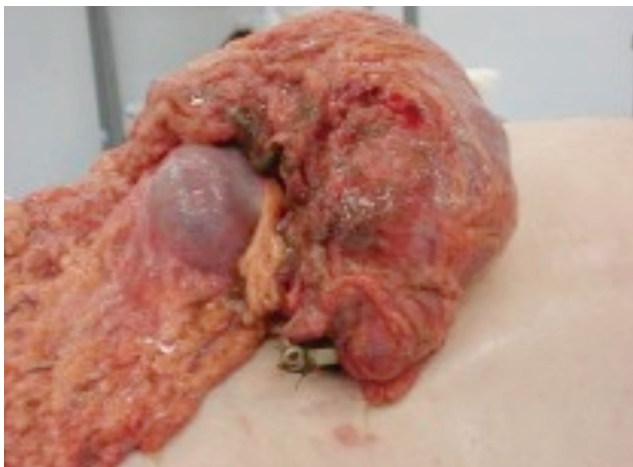

Figure 2. Colocutaneous fixation tube fixed to the intestinal segment.

DISCUSSION

Intestinal evisceration at the site of a stoma is a rare event, with few reports in the literature of this complication^{8,9}, which presents high morbimortality and incidence between 2 and 3.5%¹⁰. General morbidity associated with colostomy may vary between 20 and 30% and mortality, around 1%⁸.

Acute dehiscence of surgical incision, also called evisceration, has incidence in adults ranging from 0.4 to 3.0%¹¹ and it may present early clinical manifestation due to a number of factors, leading to ineffective healing¹². Total evisceration occurs through complete rupture of aponeurosis and, in partial evisceration, the involvement is restricted to skin and subcutaneous tissue¹³. Its clinical manifestation often occurs between the sixth and seventh days after surgery^{14,15}. The approximate interval of 30 days is considered the most critical, as in this period, the surgical wound tension is maintained mostly by the surgical synthesis material, which constitutes the main factor for proper healing maintenance¹⁶.

The risk factors most frequently related to evisceration are: anemia, increased intra-abdominal pressure (due to ascites, cough, adynamic ileum, acute urine retention and vomiting), improper healing, digestive tract cancer surgery, emergency surgery, low vitamin or zinc level, malnutrition, diabetes mellitus, advanced age – over 65 years old, multiple organ failure, fever, digestive fistulas, systemic arterial hypertension, hypoproteinemia, jaundice, shock, surgical wound infection, peritonitis, drainage holes or stomas in the surgical incision, surgical reintervention, surgery duration over three hours, inadequate suture material, uremia, corticotherapy, chemotherapy and/or radiotherapy, mechanical ventilation and technical failure, among others^{10,14-18}. To prevent evisceration, the surgeon should correct the triggering factors and, in the surgery, use proper incisions, handle tissues carefully and perform the surgical incision closure following the tissue planes^{12,15,19,20}.

When performing colostomy, some basic concepts should be taken into account, such as: location, which should be far from the surgical incision; prior demarcation; hole size, whose extension should be close to two to three fingers (around 5 cm); proper bowel mobilization, free of tension and with good blood cir-

ulation¹. In cases of low-level bowel obstruction, the colostomy approach through the abdominal cavity is usually performed in the right upper quadrant, far from bony prominences, with the extension of transverse cutaneous incision extension of around 8 cm⁸. After defining the aponeurotic cutaneous hole diameter, the muscle plane is accessed through a transrectal approach. After opening the peritoneal cavity, the colon segment to be extruded is determined and, after colostomy is performed, the colon is fixed to the skin at the mucocutaneous junction, which should be made with inabsorbable suture, such as prolene 3-0 or 4-0, our absorbable suture, such as catgut 2-0²⁰⁻²².

This case report involved some triggering factors, such as: urgency surgery, malignant colorectal neoplastic disease and increased intra-abdominal pressure, due

to the chronic obstructive pulmonary disease, factors associated with the technical failure to perform colostomy, as the hole diameter of stoma was larger than required for colon extrusion, due to the large transverse colon distension observed in the episode of acute intestinal obstruction. In the surgical approach for intestinal evisceration, the surgical practice can be defined by exploratory laparotomy combined with the creation of a new stoma or an intervention restricted to the colostomic site²³. The method adopted in this study, with resection of the eviscerated loop and new colostomy performed through the prior colostomic hole, was based the patient's clinical condition of severe respiratory failure for being less aggressive, as, in the opinion of the surgical team, large exploratory laparotomy could increase the patient's morbimortality.

RESUMO: A evisceração intestinal desenvolvida no sítio de um estoma é um evento raro, tendo elevada morbimortalidade. Sua manifestação clínica ocorre frequentemente entre o sexto e o sétimo dias de pós-operatório. Os fatores de risco mais frequentemente relacionados à evisceração são: aumento da pressão intra-abdominal, câncer do aparelho digestório, cirurgia de urgência e estomias na incisão cirúrgica. Os autores relatam o caso de um paciente do sexo masculino, com 62 anos, portador de adenocarcinoma do reto médio com abdômen agudo obstrutivo, sendo submetido à transversostomia em alça, com finalidade descompressiva. No quarto dia de pós-operatório com crise de broncoespasmo, apresentou evisceração do cólon e íleo pelo orifício abdominal colostômico. A associação de alguns fatores desencadeantes, como a cirurgia de urgência, a doença neoplásica colorretal maligna, o aumento da pressão intra-abdominal e a falha técnica na confecção da colostomia, foram determinantes para o desenvolvimento desta rara complicação pericostômica.

Palavras-chave: deiscência; evisceração; colostomia; técnicas de fechamento de ferimentos; complicações.

REFERENCES

1. Hoffman MS, Barton DPJ, Gates J, Roberts WS, Fiorica JV, Finan MA, et al. Complications of colostomy performed on gynecologic cancer patients. *Gynecol Oncol* 1992;44:231-4.
2. Londono-Schimmer EE, Leong APK, Phillips RKS. Life table analysis of stomal complications following colostomy. *Dis Colon Rectum* 1994;37:916-20.
3. Nour S, Beck J, Stringer MD. Colostomy complications: infants and children. *Ann R Coll Surg Engl* 1996;78:526-30.
4. Park JJ, Del Pino A, Orsay CP, Nelson RL, Pearl RK, Cintron JR, et al. Stoma complications. *Dis Colon Rectum* 1999;42:1575-80.
5. Duchesne JC, Wang YZ, Weintraub SL, Boyle M, Hunt JP. Stoma complications: a multivariate analysis. *Am Surg* 2002;68(11):961-6.
6. Szczepkowski M, Gil G, Kobus A. Parastomal hernia repair – Bielański Hospital experience. *Acta Chir Jugosl* 2006;53(2):99-102.
7. Cottam J, Richards K, Hasted A, Blackman A. Results of a nationwide prospective audit of stoma complications within 3 weeks of surgery. *Colorectal Dis* 2007;9(9):834-8.
8. Hines JR, Harris GD. Colostomy and colostomy closure. *Surg Clin North Am* 1977;57(6):1379-92.
9. Corsi PR, Lanterno G, Pereira CSB, Rasslan S. Evisceração Transcolostômica – Relato de Caso. *J Coloproctol* 1991;11(3):98-100.
10. Salvador A, Villalba F, Galindo P, Enguix MJ, Iglesias R, Mir J, et al. La evisceración como complicación de la cirugía abdominal. *Cir Esp* 2003;74(Suppl 1):86.
11. Col C, Soran A, Col M. Can postoperative abdominal wound dehiscence be predicted? *Tokai J Exp Clin Med* 1998;23:123-7.
12. Rodríguez-Hermosa JI, Codina-Cazador A, Ruiz B, Roig J, Gironès J, Pujadas M, et al. Factores de riesgo de dehiscencia aguda de la pared abdominal tras laparotomía en adultos. *Cir Esp* 2005;77(5):280-6.
13. Álvarez J. Evisceración. In: Álvarez J, Porrero JL, Dávila D, editores. *Cirugía de la pared abdominal*. Madrid: Arán Ediciones; 2002. p. 55-60.

14. Fagniez PL, Hay JM, Lacaine F, Thomsen C. Abdominal midline incision closure. A multicentric randomized prospective trial of 3135 patients, comparing continuous vs interrupted polyglycolic acid sutures. *Arch Surg* 1985;120:1351-3.
15. Wissing J, Van Vroonhoven TJ, Schattenkerk ME, Veen HF, Ponsen RJ, Jeekel J. Fascia closure after midline laparotomy: results of a randomized trial. *Br J Surg* 1987;74:738-41.
16. Carter D. The surgeon as a risk factor. *BMJ* 2003;326:832-3.
17. Docobo-Durantez F, Sacristán-Pérez C, Flor-Civera B, Liedó-Matoses S, Kreisler E, Biondo S. Estudio clínico aleatorizado entre sutura de polidioxanona y de nylon en el cierre de laparotomía en pacientes de riesgo. *Cir Esp* 2006;79(5):305-9.
18. Portilla F, Flikier B, Espinosa E, Utreta A, Rada R, Vega J, et al. Estudio aleatorizado sobre la utilización de mallas reabsorbibles para la prevención de la evisceración en la cirugía colorrectal. *Cir Esp* 2008;83(1):12-7.
19. Riou JP, Cohen JR, Johnson H Jr. Factors influencing wound dehiscence. *Am J Surg* 1992;163:324-30.
20. Webster C, Neumayer L, Smout R, Horn S, Daley J, Henderson W, et al. Prognostic models of abdominal wound dehiscence after laparotomy. *J Surg Res* 2003;109:130-7.
21. Bouillot JL, Aouad K. Traitement chirurgical des complications des colostomies. In: *Encyclopedie Médico-Chirurgicale. Techniques chirurgicales – Appareil digestif*, 40-545, Paris: Techniques; 2002. 12p.
22. Keighley MRB. Estomas. In: Keighley MRB, Pemberton JH, Fazio VW, Parc R. *Atlas de Cirurgia Colorretal*. Rio de Janeiro: Revinter; 1999, p 61-91.
23. Gallot D. Traitement chirurgical des complications des colostomies. In: *Encyclopedie Médico-Chirurgicale. Techniques chirurgicales – Appareil digestif*, 40-545, Paris: Techniques; 1990. 10p.

Correspondence to:

Valdemir José Alegre Salles
Rua José Bonani, 199, Independência
CEP 12031-260 – Taubaté (SP), Brazil
E-mail: vjasia@gmail.com